



1749/23



अ० भा० आ० सं० अस्पताल / A.I.I.M.S. HOSPITAL
बहिरंग रोगी विभाग / Out Patient Department

अस्पताल के अन्दर धूम्रपान मना है। / SMOKING IS PROHIBITED IN HOSPITAL PREMISES



संस्थागत चिह्न

एकक/Unit
विभाग/Dep



UHID: 105487764

Dept No: 20210030011856

अरुण राठौर / ARUN RATHOR

D/O RAMU RATHOR
4Y 6M 12D / F (संज्ञित)
VILL AND PO SAHLADI PUR, DS JALON,
UTTAR PRADESH, Pin: 0, NOA
Ph: 9882358558 General Rs. 0
Follow Up Patient

Queue /
संख्या

C-217

F5

Unit-I, PCSC PAEDS

OPR-6

वर्गीकृत सं० / O.P.D. Regn. No.

पता / Address



Reporting: 01/12/24
01080024

निदान/Diagnosis

दिनांक/Date

उपचार/Treatment

17-12
HE:- 100cm

Advice

- ① TIS vit.D / CATT POU 3 ALP
HbA, C I RBS / Lipid profile
USG abdomen date
- ② flu @ PCSC clinic on 21/12/24
2 PM

Nikita

DR. RUKSANA SHAMQUE PR
DM Resident
Pediatric Oncology
AIIMS, New Delhi

शरीरमाद्यं खलु धर्मसाधनम्



CLEAN AND GREEN AIIMS / एम्स का यही संकल्प, स्वच्छता से काया कल्प

अंगदान-जीवन का बहुमूल्य उपहार / ORGAN DONATION - A GIFT OF LIFE

O.R.B.O., AIIMS, 26588360, 26593444, www.orbo.org Helpline - 1060 (24 hrs service)



meraaspatal.in



ALL INDIA INSTITUTE OF MEDICAL SCIENCES, NEW DELHI
DEPARTMENT OF PEDIATRICS
UNIT SUMMARY

NAME: Arobi Rathor	AGE: 1 year 9 months	SEX: Male	Bed No: C6/33
UHID: 105487764	Date of Admission: 29/07/21	Date of discharge: 9/8/21	
DIAGNOSIS: Opsoclonus Myoclonus syndrome under evaluation			
Consultants In charge: Prof. Madhulika Kulkarni, Prof. Sheffali Gulati, Prof. V Jain, Dr. Neerja Gupta, Dr. Biswaroop Chakrabarty, Dr. Prashant Jain, Dr. Rajni Sharma.			
ADDRESS: VILL AND PO SAHJADI PUR DS JALON			Mob No: 8882358558

PNC 100/2-1

Chief Complaints:

Abnormal movements of head, body and limbs x 4 months
Difficulty in walking x 4 months
Difficulty in sitting and speaking x 4 months

History of Presenting Illness:

Child was apparently normal 4 months back when she developed unsteady gait and started crawling. Child also had difficulty in sitting and speaking, these movements were present even during sleep.
No h/o altered sensorium
No h/o seizures
No h/o fever/vomiting/loose motion
No h/o loss of consciousness
No h/o head injury
No h/o measles
No h/o facial weakness/deviation
No h/o breathlessness

Past history: No history of similar illness in the past

Birth history: FTMVD, birth weight not known, cried at birth, no adverse perinatal events.

Immunization history: Immunised for age as per NIS

Family history: second born out of non consanguineous marriage, no history of similar illness in family.

Developmental history:

Gross: sits with support at 6 months
Sits without support at 8 months
Stands without support at 11 months

Language: cooing at 1 month

Monosyllables at 6 months

Bisyllables at 1 year

Social: Recognises mother at 3 months

Stranger anxiety at 6 months

Inj. DPT 0.5 ml IM @ 0/1/6 mo.

Inj. Hib 0.5 ml IM stat

Inj. HBV 0.5 ml IM stat

Inj. inactivated HAV @ 0/6 mo.
0.5 ml IM

Inj. PCV 0.5 ml IM stat

Inj. typhoid conjugate vaccine 0.5 ml

Pin @ ICSC clinic on 21/11/2021
reports

Dr. RUKSANA SIDDIQUE P.R.
Resident
Pediatric Oncology
AIIMS, New Delhi

Dr. R.
(R.)

Hematological 9.3 $\frac{8280}{3550}$ 3.43106
3012124

③ Vaccination

Advise and Plan

① USG abdomen + U & 3 monthly.
 (Bum gun) ✓

② TIS vit D
 $\text{Ca}^{++}/\text{PO}_4^{3-}/\text{ALP}$

HbA, C, ABS / lipid profile

③ Inj. gPV 0.1 ml id @ 0/2/6 mo

cosmp va
 (205)

check high
 CPAA
 react
 gonorr
 centile

Inj. MMR 0.5 ml SC @ 0/3 mo

Inj. varicella 0.5 ml SC @ 0/1

11/8/24 4/11/24 1/9/24

OMAS / (L) NB 2 HIO in sep 22
↓
relapse

(Primary upfront
resection in
sawal . Dec 2021)

(2nd Rituximab/surg)
+ b ACTH
↓

stopped since sep 23

(a) Limb ds ~

• past jointing / tumors ⊕

cognition (ny)

no nystagmus

~ last USA
abdomen

June 24 ~ (N)

cs abdomen

⊕ pelvis

(may 25)

~ (N)

(b) late effects ~

→ enthn ~ wt @ 25th - 50th centile

ht @ 3rd - 10th centile

(N) ge
velo

→ metabolic ~

→ to assess

Bone health ~

9/8/22

on 4cm tapering
no fresh
osteoplasia

- clinically stable
- no acute implant
- on tapering ACT4.
- USX abs - (2) study

NB/OMAS/ clinically stable
chronic weight gain
on tapering ACT4.

TOCPAA.

- (1) cont ACT4.
0.6ml ~~to~~ till mark 15
1M 0.1)
- (2) 0.5 ml 0.1 from 15 R mark
15 R mark

- (3) Ech incoygru
- (4) Endocervix carcinoma
↓
growth 2 fl. on 3 on
= probly sterile

Next apt 20/4/22
27/4/22

sub
Tong
w/ 2.5
tumour
tapering
of ACT4

ht
wt
→ 83 cm
→ 3 kg 16 kg

26/2/22

- No fresh complaints
- on Acta tapering

on tapering Act 74

follow schedule

At present pt → 0.6 mg 104
= O/E well

PSC rags 1.73/22

Subs try to
make medication
at home

No other

PSC

O/E all duties
no specific drug
USG all over

upn

fulgura
1.71/22
surgery

08-01-2022

Dr.

0 19 ACTH 0.7 ml 121 OD + 4 weeks

डॉ. जगदीश प्रसाद मीना
Dr. Jagdish Prasad Meena
सह-आचार्य / Associate Professor
बालरोग चिकित्सा विभाग / Department of Pediatrics
आ.भा.आ.सं. नई दिल्ली / A.I.I.M.S., New Delhi-110029

29/1/22

B

1/2022

OMAS - Resected NB
Margins +, (2 lesions removed)
Histopath / myc needs R/V

ham

① Flu on 12/1/2022, 9AM
Room 30

Gan

Kindly provide OPD appointment

19/1/22



29/1/22

Pelvic NB.

Baseline ?L2, non-metastatic NB.

(extension into neural foramen)

1yr at presentation.

Differentiating

Low MKI

N-myc +ve.

Margins +ve.

Low risk.

On ACTH tapering

OMAS passive.

C/D/W Dr Aditya.

Advised follow-up.

PCSC file.

Sr. Toney.

OPD appointment.

26/2/22.

Meerak

23 | 12 | 2021

Mass excised

HPE awaited

No complaints

On ACTH for OMAS.

2 separate lesions
2x2 | S₁ - S₃
3x2cm | extension
No |
No Spill | plus

- Inj ACTH to continue. 0.8ml IM daily

- Chohanam to continue

- To meet Ped Neurology team

[To decide re Chohanam
Dose & schedule of ACTH]

- Urgent HPE report

Please give 1057.

Review in
Monday

Rev 3/1/22 POC.

Al.

Dr. Aditya Kumar Gupta
सह आचार्य/Associate Professor
बालरोग अंकोलाजी/Pediatric
बालरोग चिकित्सा विभाग/Department
अ.भा.आ.स., नई दिल्ली/A.I.I.M.S., New Delhi-110029

c/s/b. SR Paede neuro. | c/d/w Prof. S. Gupta

c/o OMAS | Presacral mass | Pelvic neuro
(Revised in Sept.)

DNCGT.
July → Received.
IVIg

↓ Hb
ACTH (Complete response +)

Received full dose ~ 3 1/2 months.

Completed
8/2/22

9999380038

Diagnostic Work UP & Risk Stratification

CECT Abdomen → 3 x 2.4 x 9 cm
(6/9/21) S2 to S4

Extension of soft t/s in
(R) S2 sacral foramina
→ associated foramen expansion
→ minimal soft t/s.
seen at S3 foramen level
closely abutting sacrum post
Ant abutting recto sigmoid
→ loss of fat plane.

↳ Looks like L2 INRG

MIBG → concentrating → no mets
(11/8/21)

VMA (29/8/21) - 13.47 (N)

Penilin — 6.85
(19/8/21)

BMA (23/8/21) → No mets

me of treatment protocol

NB → INRG L2.

Please
a card

14/10/21



18/10/21

Rc discussion - Presacral homogeneous
mass S₁-S₃ vertebrae
extending into neural foramina
No IDRF
few calcifications ⊕

Seen by Dr. Sandeep Agarwala in

mass is amenable for surgery

Called in PSOPD on 20/10/21

Adv

- To follow up in day care daily for ACH.
- PU in POC after 1 week

Sub



डा. बी. आर. अम्बेडकर संस्थान रोटरी कैंसर अस्पताल
Dr. B.R. Ambedkar Institute Rotary Cancer Hospital
अ.भा.आ.स. अस्पताल/A.I.I.M.S. HOSPITAL

OPR-6

एक/Unit
विभाग/Dept.

नाम/Name

DR. B.R. AMBEDKAR INSTITUTE NEW DELHI
IRCH No. 264229
Clinic: Paed Surgery Clinic
Dept: PAEDIATRIC SURGERY-IRCH
General
Name: अरोहि राठोर
Name: AROHI RATHOR
D.O: RAMJI RATHOR
Phone No. 8882358558
Address: VILL. AND PO SAHJADI PUR DS JALON, UTTAR PRA.
Pin: 201008, INDIA
Reg. Date: 07/11/2021
Clinic No. 2021-4-56
Sex/Age: 3Y
Room: 6 (Shift: Afternoon)

ISES

10.
म तिथि/Date of Birth

निदान/Diagnosis

OMS : presacral neuroblastoma

दिनांक/Date

उपचार/Treatment

6/3/21
12/3
6/6/21
10/6/21

Adm
- DIRC

- Review in IRCH OPO on 14/3/21
@ 2pm

Kindly
start.

60

27 MAR 2021

filed in

Ready for review
14/10/21

1/21

DIRC
13/10/21

- Heterogeneous 3x1x3cm in presacral
region

Calcification present

(Rt) neural foramen extension
@ S1-S2 and S2-S3 level

4/5/21
10

On 28/3/21 CECT Abdomen

मदान-जीवन का बहुमूल्य उपहार/ORGAN DONATION - A GIFT OF LIFE
AIIMS, 26588360, 26593444, www.orbo.org Helpline: 1060 (24 hrs service)
गियों के लिए धर्मशाला की सुविधा उपलब्ध है/Dharamshala facility is available for outstation patients

11/10/2021
25/10/21

Kindly review
drugs.

Registered in POC
Plan

① CT Needs d/v
→ if L2 →
② Ask surgeons if can be
excised

→ If yes - Excise
→ If no - consider
Biopsy → remove
→ Chemo
↓
then surgery

→ If L1 → Excision
upfront

② CPAA
CANKIDS → To help c
AETH please.

Meenakshi ji

③ R/V on Thursday 14/10/2021
2PM, 1

PCSC file for complete
& decision on Surgery vs
biopsy

25/10/21
Gang

CANKIDS

Please help

④ sup septran
A/D.

⑤ Tab clonazepam 0.2mg
1/2 tab As

Gang



डा. बी. आर. अम्बेडकर संस्थान रोटरी कैंसर अस्पताल
Dr. B.R. Ambedkar Institute of Health Sciences - Cancer Hospital
ment
ITAL PREMISES

OPR

DR. B.R.A. ICHLAHMS, NEW DELHI

Reg. Date: 07/10/2021

Charg. No. 2021/04056

IRCH No. 264229

Clinic: Paed Surgery Clinic

Deptt. PAEDIATRIC SURGERY-IRCH

General

नाम आरोहि राठोर

Name: AROHI RATHOR

D.O. RAMU RATHOR

Phone No. 8882358558

Address VILL AND PO SAHJADI PUR DS JALON, UTTAR PRADESH,

Pin 0, INDIA



UHID-105487764

P.D. Regn. No.

जन्म तिथि/Date of Birth

एकक/Unit
विभाग/Dept.

नाम/Name

निदान/Diagnosis

उपचार/Treatment

दिनांक/Date

File - not retrieved.

Excision - 13/12/2021.

Currently asymptomatic.

On sup ACTH 2mg/day.

Adv. - Flu & CECT - chest + abd + Pelvic. on 4/8/22.

Ref.
Ped Surg.

6
06 APR 2023

14/7/22
Kindly issue
file from
SRADP

14/7/22

patient fit for procedures
To be reviewed before Se.

from
SRADP

4/8/22

6/21
11/8

File please

Msu

Ad

- Review on 11/8/22 OCT report

without chd

W
an

अंगदान-जीवन का बहुमूल्य उपहार/ORGAN DONATION - A GIFT OF LIFE

O.R.B.O., AIIMS, 26588360, 26593444, www.orbo.org Helpline - 1060 (24 hrs service)

बाहर से आने वाले रोगियों के लिए धर्मशाला की सुविधा उपलब्ध है/Dharamshala facility is available for outst



अ० भा० आ० सं० अस्पताल / A.I.I.M.S. HOSPITAL
बहिरंग रोगी विभाग / Out Patient Department

अस्पताल के अन्दर धूम्रपान मना है / SMOKING IS PROHIBITED IN HOSPITAL PREMISES



शरीरमाद्यं खलु धर्मसाधनम्

New Patient
CLINIC NO. 204/2021
Dept. Reg. 2021/001/0052113

OPR-6

एकक/Unit
विभाग/Dept.

Patient/POC/Unit-1 Ward/Room: 14
Name: अरुण राधो Day: Monday
Name/MS: ARUN RATHO Gender: M Age: 15
Date: 12/11/21
D/O: ARUN RATHO

ल सं०/O.P.D. Regn. No.

पता/Address

PH. 8862318118
UNITD : 101487764 DATE: 18/10/2021

POC-211/21

निदान/Diagnosis

OMAS - NB L1

दिनांक/Date

उपचार/Treatment

11.11.21

11.11.21

Notes in Quico Capry

NV after 1 meal in POC

11.11.21

Today's ORD card
3/11/21



डॉ. जगदीश प्रसाद मीना
Dr. Jagdish Prasad Meena
सह-अध्यापक / Associate Professor
बालरोग चिकित्सा विभाग / Department of Pediatrics
अ.भा.आ.सं. नई दिल्ली / A.I.I.M.S., New Delhi-110029

11.11.21



CLEAN AND GREEN AIIMS / एम्स का यही संकल्प, स्वच्छता से काया कल्प

अंगदान-जीवन का बहुमूल्य उपहार / ORGAN DONATION - A GIFT OF LIFE

O.R.B.O., AIIMS, 26588360, 26593444, www.orbo.org Helpline - 1060 (24 hrs service)



meraas



ALL INDIA INSTITUTE OF MEDICAL SCIENCES (AIIMS)

Radiology Observation Scheduling & Request Form

AIIMS PATIENT IDENTIFICATION

Name: ANAND KUMAR

UID No: 10487746

Address: PILL AND POKHRIAN PUR DE JALIN PUR

Age: 1 year 7 months 4 days

Sex: Female

Observation Type:

CTSCAN

Patient Name:

NEW-231101 AS LIPS

Room No:

IN 50 Panditji 0

Recommended by:

Observation Name:

Scheduling Date:

Queue No:

Department:

CTCT PELVIC ABDOMEN

WISCONSIN 3000

0

Panditji

ATTEND TO BRING THE FOLLOWING/दी गई प्रविष्टिबद्ध जानकारी:

PATIENT TO REPORT IN CT ROOM NUMBER 3	1. रोगी सीटी कमरा नंबर 3 में रिपोर्ट करे
NON IONIC CONTRAST 100ML [NETTX 350/300]	2. नॉइयानिक कॉन्ट्रास्ट: 100मी ली [जेनेटिक्स इओमेरॉन(400)/इओपामोरो(300) /ओनिप्राकए(300)/उल्ट्राविस्ट(300)
BERON/400/OMNIPAQUE (300) FASTING FOR 6 HOURS BEFORE INVESTIGATION	3. जांच से 6 घंटे पहले तक कुछन खाओ
LOOD UREA,SERUM CREATININE NOT	4. रक्त युवरीया क्रियेटिनिन की रिपोर्ट
EASE PAY RS 750/-	5. कृपया भुगतान रुपये 750 / -
ING ALL OLD X RAYS AND OTHER INVESTIGATIONS ON THE DAY OF INVESTIGATION	6. सभी पुराने एक्सरे और अन्य जांचला ने टेस्ट के दिन
EASE BRING ONE ATTENDANT WITH YOU	7. मरीज अपने रिश्तेदार के साथ आइए

3 खंड लसीट

NT. I HAVE BEEN EXPLAINED THE COMPLICATIONS AND RISKS ASSOCIATED WITH IONIC/NON IONIC CONTRAST MEDIA. I HEREBY GIVE MY CONSENT FOR INJECTION OF IONIC/NON IONIC CONTRAST MEDIA BY ANY ROUTE.

मैंने इयानिक और नॉइयानिक कॉन्ट्रास्ट मीडिया इंजेक्शन से सम्बद्धित जटिलताओं, जोखिमों के बारे में समझाया गया है। मैं एतद्वारा किसी भी मार्ग द्वारा नॉइयानिक कॉन्ट्रास्ट मीडिया का इंजेक्शन के लिए अपनी स्वीकृति देता / देती हूँ।

SIGNATURE OF PATIENT OR ATTENDANT:

DATE:

NUMBER:

NB: We recommend you to buy the contrast from Amrit Pharmacy which is situated within AIIMS campus.

हम आपको अमृत फार्मसी से कंट्रास्ट खरीदने की सलाह देते हैं जो एम्स परिसर के भीतर स्थित है।

Investigation room only after screening in PRC. Show your wrist band for entering the room

निर्गम के बाद ही जांच कक्ष में जाएं। कमरे में प्रवेश करने के लिए अपनी कलाई बैंड दिखाएं



अ० भा० आ० सं० अस्पताल/A.I.I.M.S. HOSPITAL
बहिरंग रोगी विभाग / Out Patient Department
अस्पताल में अन्दर धूम्रपान मना है।/ SMOKING IS PROHIBITED IN HOSPITAL PREMISES



OPR-6

एकक/Unit _____
विभाग/Dept. _____

बहिरंग रोगी संकीर्ण सं०/O.P.D. Regn. No. _____

नाम/Name	पिता/पुत्र/पत्नी/पुत्री FATHER/MOTHER	लिंग Sex	आयु Age	पता/Address
Paediatric CL No 20210030006159 UHID: 105487764 AROHI 1YEAR9M14	Paediatric Queue No F14 Room 10 UHID 105487764 29-01-2022			

निदान/Diagnosis

उपचार/Treatment

दिनांक/Date

9
14-K9

Paediatric
CL No: 20210030006159
UHID: 105487764
AROHI 1YEAR9M14

UHID: 105487764
Date 26/02/2022
R no 14 Q No: F6
Paediatric

15-K9

no new complaints
OMAS / Reuter
NB.

Definitely
bow mal
range - re
malaga + re

on Lapary ACT 14

Definitely in malaga

8/3/22

KSR

10/3/22

A-9767
10/3/22



CLEAN AND GREEN AIIMS / एम्स का यही संकल्प, स्वच्छता से काया कल्प

अंगदान-जीवन का बहुमूल्य उपहार/ORGAN DONATION - A GIFT OF LIFE

O.R.B.O., AIIMS, 26588360, 26593444, www.orbo.org Helpline - 1060 (24 hrs service)





अ० भा० आ० सं० अस्पताल / A.I.I.M.S. HOSPITAL
बहिरंग रोगी विभाग / Out Patient Department

अस्पताल के अन्दर धूम्रपान करना नहीं / SMOKING IS PROHIBITED IN HOSPITAL PREMISES

Form Reg. 2021/2003/00000113

OPR-6

Registration/Patient ID

OPR-6

NAME: अरवि राय

AGE: 34

NAME: ARVIND RAY

AGE: 34

DOB: 10/08/1987

SEX: M

DOB: 10/08/1987

SEX: M

DOB: 10/08/1987

SEX: M

DOB: 10/08/1987

SEX: M

DOB: 10/08/1987

SEX: M

DOB: 10/08/1987

SEX: M

DOB: 10/08/1987

SEX: M

DOB: 10/08/1987

SEX: M

DOB: 10/08/1987

SEX: M

DOB: 10/08/1987

SEX: M

DOB: 10/08/1987

SEX: M

DOB: 10/08/1987

SEX: M

DOB: 10/08/1987

SEX: M

DOB: 10/08/1987

SEX: M

DOB: 10/08/1987

SEX: M

DOB: 10/08/1987

SEX: M

DOB: 10/08/1987

SEX: M

DOB: 10/08/1987

SEX: M

DOB: 10/08/1987

SEX: M

DOB: 10/08/1987

SEX: M

DOB: 10/08/1987

SEX: M

DOB: 10/08/1987

SEX: M

DOB: 10/08/1987

SEX: M

DOB: 10/08/1987

SEX: M

DOB: 10/08/1987

SEX: M

DOB: 10/08/1987

SEX: M

DOB: 10/08/1987

SEX: M

DOB: 10/08/1987

SEX: M

DOB: 10/08/1987

SEX: M

DOB: 10/08/1987

SEX: M

DOB: 10/08/1987

SEX: M

DOB: 10/08/1987

SEX: M

DOB: 10/08/1987

SEX: M

DOB: 10/08/1987

SEX: M

DOB: 10/08/1987

SEX: M

DOB: 10/08/1987

SEX: M

DOB: 10/08/1987

SEX: M

DOB: 10/08/1987

SEX: M

DOB: 10/08/1987

SEX: M

DOB: 10/08/1987

SEX: M

DOB: 10/08/1987

SEX: M

DOB: 10/08/1987

SEX: M

DOB: 10/08/1987

SEX: M

DOB: 10/08/1987

SEX: M

DOB: 10/08/1987

SEX: M

DOB: 10/08/1987

SEX: M

DOB: 10/08/1987

SEX: M

DOB: 10/08/1987

SEX: M

DOB: 10/08/1987

SEX: M

DOB: 10/08/1987

SEX: M

DOB: 10/08/1987

SEX: M

DOB: 10/08/1987

SEX: M

DOB: 10/08/1987

SEX: M

DOB: 10/08/1987

SEX: M

DOB: 10/08/1987

SEX: M

DOB: 10/08/1987

SEX: M

DOB: 10/08/1987

SEX: M

DOB: 10/08/1987

SEX: M

DOB: 10/08/1987

SEX: M

DOB: 10/08/1987

SEX: M

DOB: 10/08/1987

SEX: M

DOB: 10/08/1987

SEX: M

DOB: 10/08/1987

SEX: M

DOB: 10/08/1987

SEX: M

DOB: 10/08/1987

SEX: M

DOB: 10/08/1987

SEX: M

DOB: 10/08/1987

SEX: M

DOB: 10/08/1987

SEX: M

DOB: 10/08/1987

SEX: M

DOB: 10/08/1987

SEX: M

DOB: 10/08/1987

SEX: M

DOB: 10/08/1987

SEX: M

DOB: 10/08/1987

SEX: M

DOB: 10/08/1987

SEX: M

DOB: 10/08/1987

SEX: M

DOB: 10/08/1987

SEX: M

DOB: 10/08/1987

SEX: M

DOB: 10/08/1987

SEX: M

DOB: 10/08/1987

SEX: M

DOB: 10/08/1987

SEX: M

DOB: 10/08/1987

SEX: M

DOB: 10/08/1987

SEX: M

DOB: 10/08/1987

SEX: M

DOB: 10/08/1987

SEX: M

DOB: 10/08/1987

SEX: M

DOB: 10/08/1987

SEX: M

DOB: 10/08/1987

SEX: M

DOB: 10/08/1987

SEX: M

DOB: 10/08/1987

SEX: M

DOB: 10/08/1987

SEX: M

DOB: 10/08/1987

SEX: M

DOB: 10/08/1987

SEX: M

DOB: 10/08/1987

SEX: M

DOB: 10/08/1987

SEX: M

DOB: 10/08/1987

SEX: M

DOB: 10/08/1987

SEX: M

DOB: 10/08/1987

SEX: M

DOB: 10/08/1987

SEX: M

DOB: 10/08/1987

SEX: M

DOB: 10/08/1987

SEX: M

DOB: 10/08/1987

SEX: M

DOB: 10/08/1987

SEX: M

DOB: 10/08/1987

SEX: M

DOB: 10/08/1987

SEX: M

DOB: 10/08/1987

SEX: M

DOB: 10/08/1987

SEX: M

DOB: 10/08/1987

SEX: M

DOB: 10/08/1987

SEX: M

DOB: 10/08/1987

SEX: M

DOB: 10/08/1987

SEX: M

DOB: 10/08/1987

SEX: M

एकक/Unit

विभाग/Dept.

नाम/Name

J. Regn. No.

पता/Address

निदान/Diagnosis

दिनांक/Date

उपचार/Treatment

56

9.212

OMAS with ? Neuroblast

admitted 29/7/21 - 9/8/21.

(IVIg received @ 2g/kg 30/7 - 1/8)

ACTH → 1ml ^{11/11} ~~10/10~~ (from 3/8/21)

MIBG → 11/8/21. (C/o mass lesion

presacral
para rect

CD-19 (52%)

4224.6 cells/mL

response to ACTH (+).

but persisting irritability
unable to sit.

truncal ataxia.

operclosure (+).

myoclosure +

OMAS +
URI
on 24/8/21

Cough (+) since 6-7 days
on ACTH. → Paeds em

(COVID)

Stopped on 24/8/21

Syp. Prednisolone (5ml/sug) → 2.5m

↓
C5 day es
(CD-19)



AIIMS
M-JAY
आरोग्य सेवा
jay.gov.in

CLEAN AND GREEN AIIMS / एम्स का यही संकल्प, स्वच्छता से काया कल्प

अंगदान-जीवन का बहुमूल्य उपहार / ORGAN DONATION - A GIFT OF LIFE

O.R.B.O., AIIMS, 26588360, 26593444, www.orbo.org Helpline - 1060 (24 hrs service)

Plan Ritu



अ० भा० आ० सं० अस्पताल / A.I.I.M.S. HOSPITAL
बाहिरंग रोगी विभाग / Out Patient Department

अस्पताल के अन्दर धूम्रपान बन्दा है / SMOKING IS PROHIBITED IN HOSPITAL PREMISES



Follow Up Patient
Reg. No. 2021/003/0008339

General / P.D.

Specialty / Paediatric

Dr. Arun Kumar

Dr. Arun Kumar

Dr. Arun Kumar

Dr. Arun Kumar

Dr. Arun Kumar

Dr. Arun Kumar

Dr. Arun Kumar

Dr. Arun Kumar

Dr. Arun Kumar

Dr. Arun Kumar

Dr. Arun Kumar

Dr. Arun Kumar

Dr. Arun Kumar

Dr. Arun Kumar

Dr. Arun Kumar

Dr. Arun Kumar

Dr. Arun Kumar

Dr. Arun Kumar

Dr. Arun Kumar

Dr. Arun Kumar

Dr. Arun Kumar

Dr. Arun Kumar

Dr. Arun Kumar

Dr. Arun Kumar

Dr. Arun Kumar

Dr. Arun Kumar

Dr. Arun Kumar

Dr. Arun Kumar

Dr. Arun Kumar

Dr. Arun Kumar

Dr. Arun Kumar

Dr. Arun Kumar

Dr. Arun Kumar

Dr. Arun Kumar

Dr. Arun Kumar

Dr. Arun Kumar

Dr. Arun Kumar

Dr. Arun Kumar

Dr. Arun Kumar

Dr. Arun Kumar

Dr. Arun Kumar

Dr. Arun Kumar

Dr. Arun Kumar

Dr. Arun Kumar

Dr. Arun Kumar

Dr. Arun Kumar

Dr. Arun Kumar

Dr. Arun Kumar

Dr. Arun Kumar

Dr. Arun Kumar

Dr. Arun Kumar

Dr. Arun Kumar

Dr. Arun Kumar

Dr. Arun Kumar

Dr. Arun Kumar

Dr. Arun Kumar

Dr. Arun Kumar

Dr. Arun Kumar

Dr. Arun Kumar

Dr. Arun Kumar

Dr. Arun Kumar

OPR-6 Paediatric

वैद्यकीय पंजीकृत सं./O.P.D. Regn. No.

105487764

आयु
Age

पता/Address

8882358558

Diagnosis

Date

9.4.15

40 OMAS

उपचार/Treatment

Doc: 7/10/19

8/2

Abn movement x 4 months
Diff in walking x 4 months
Diff in sitting & speaking x 4 months
O/E: vitals - (N)
P/A - Not palpable.

MIBG → 3 x 1.6 x 3.1 cm tumor

? NB

Plan

- (1) CBC / LFT / RFT / Renitin / LDH
- (2) Daycare → BMA + Bx (Date)
- (3) CECT Abdomen + Pelvis
- (4) Urinary VMA → 'CAN KIDS'

CLEAN AND GREEN AIIMS / एम्स का यही संकल्प, स्वच्छता से काया कल्प

अंगदान-जीवन का बहुमूल्य उपहार / ORGAN DONATION - A GIFT OF LIFE

O.R.B.O., AIIMS, 26588360, 26593444, www.orbo.org Helpline - 1060 (24 hrs service)



My Hospital
meraaspatal.nhp.gov.in

Date: 22/10/2021

DOB: 2/10/2019

Bed no: OPD

RADIOLOGY UNIT रेडियोलोजी एकक

डा. बी. आर. अम्बेडकर संस्थान रोटरी कैंसर अस्पताल, अखिल भारतीय आयुर्विज्ञान संस्थान, नई दिल्ली-110029
DR. BR Ambedkar Institute Rotary Cancer Hospital, All India Institute of Medical Sciences, New Delhi-110029

APPOINTMENT FOR RADIOLOGICAL TEST रेडियोलोजी टेस्ट की तारीख

Name of the Patient: Abhi RathiUHID No. 105487764Age/Sex: 2/f

IRCH No.

Scheduled date तारीख 30/12/22Room No. कमरा नं. 43 / 49 / 46 / 30

Please report at समय: 8.30 am

Name of the Test / Procedure टेस्ट का नाम

Test	Type	Body part (s)
CT scan सीटी स्कैन	CECT, NCCT, HRCT Multiphase CT, CT angiography	Head, Orbit, Face-Neck, Chest, Abdomen, Pelvis, other....
Ultrasound अल्ट्रासाउंड	Abdomen-Pelvis, KUB, Neck, Breast, Scrotum, TVS, TRUS, other....	
Colour Doppler डॉपलर	Upper limb, Lower Limb, Other.....	
GI tract study बैरियम	Barium Swallow, Barium Follow Thru, Distal Cologram, Gastrograffin Study, other....	
Urinary study आईवीपी	IVP, MCU, other....	
Mammography मेमोग्राफी	Bilateral, Right, Left	
Other अन्य		

Signature of booking clerk/officer

Date given on: 11/8/22

Please read carefully and follow checked ✓ instructions चिन्हांकित ✓ सूचनाओं का पालन करें :

- ☐ Bring contrast injection Iomeprol 400mg/Iohexol 350mg/Iobitridol 350mg/other equivalent.....ml वह दवा साथ
- ☐ Fasting for 4 hours (only water or medicines are allowed) 4 घंटे खाली पेट रहें (पानी, दवाएं ले सकते हैं)
- ☐ Do not pass urine for 3-4 hours 3-4 घंटे पेशाब रोके रहें.
- ☐ Bring 1 litre of drinking water for you पीने का पानी साथ लाएं.
- ☐ Bring on adult attendant with you एक वयस्क साथी साथ लाएं.
- ☒ Bring previous X-rays or other films, if any पुराने एक्सरे या फिल्में साथ लाएं.
- ☐ Pay Rs. 200/300/750/1500/..... at Cash Counter no. 13 (each body part is charged separately) इतना शुल्क जमा करें
- ☐ Special instruction विशेष सूचनाएं

सीटी स्कैन एवं मेमोग्राफी
रिपोर्ट कमरा सं. 45 से प्राप्त

General information सामान्य जानकारीयां :

Contrast injection during CT scan can occasionally cause side effects ranging from mild allergy like itch severe breathlessness, hypotension or shock, These cannot be predicted but chances are higher in those with history of asthma or allergy to medicine. So please inform if you have history of asthma or allergy to any medicine. सीटी स्कैन में कंट्रास्ट दवा के इंजेक्शन से कभी कभी दुष्परिणाम (उल्टी, खुजली, शॉक इत्यादि) हो सकते हैं, यदि आपको दवा का एलर्जी है तो पहले बताएं.

Ladies if you could be pregnant, inform radiographer, nurse or doctor before the test महिलाएं यदि गर्भवती हैं तो पहले बताएं।
Your test is likely to be over before 1 pm आपका टेस्ट 1 बजे के पहले पूरा हो सकता है.

Report will be sent to OPD counter No. 9 or ward after two working days रिपोर्ट दो दिन के बाद काउंटर 9 या वार्ड में भेज दी जाएगी.

Consent of the Patient for contrast Injection कंट्रास्ट इंजेक्शन के लिए रोगी की सम्मति।

I have been explained the risks associated with iodinated contrast medium injection. I hereby give my consent for contrast media to me by any route deemed necessary मुझे कंट्रास्ट इंजेक्शन के दुष्परिणाम की जानकारी दी गई है। मैं कंट्रास्ट इंजेक्शन के लिए अपनी सम्मति प्रदान करता हूँ/ करती हूँ.

Patient or attendant

Name

Relation with the Patient



अ० बा० आ० रा० अस्पताल / A.I.I.M.S. HOSPITAL
बहिरंग रोगी विभाग / Out Patient Department

अस्पताल के भीतर धूम्रपान एवं शराब पीना वर्जित है / Smoking is prohibited in hospital premises



डॉ. बाली अग्रवाल
Dr. Baldev Aggarwal
MD, FRCS, FRCR, FRCR (Surg)
(Surgical Pathology)

रोगी का नाम / Name: _____
रोग / Dept: _____
रोगी का पता / Address: _____

रोगी का नाम / Name: _____
रोग / Dept: _____
रोगी का पता / Address: _____

रोगी का नाम / Name: _____
रोग / Dept: _____
रोगी का पता / Address: _____



रोगी का नाम / Name: _____
रोग / Dept: _____
रोगी का पता / Address: _____

रोग / Diagnosis

Neuroblastoma ± Opsoclonus & Myoclonus - Ataxia
संज्ञा / Treatment

दिनांक / Date
28/10/21

25/F
1/10/21

No regression of milestones -
9 months

7/10/21
Peds 1RCH
Peds SX Room No. 6.
Sub St Jude
7838926783

- Difficulty in walking ± unsteadiness
- Frequent falls.
- Progressive in nature with occasional episodes of myoclonic jerks.
- Abnormal chaotic eye movements.
- No h/o fever, no abd pain, lump.
- No normal passage of stool & urine.
- Not started on chemo.
- Reviewed in Peds Neuro → Started on Inj (started on 3/8/21)
- Referred to Peds Onco as W/G abd shw Presacral mass (AIIMS - 24/8/21)
↓
Bone Marrow Bx (23/8/21) (230821/19-A)
- No metastasis.



CLEAN AND GREEN AIIMS / एम्स का यही संकल्प, स्वच्छता से काया कर्म

अंगदान-जीवन का बहुमूल्य उपहार / ORGAN DONATION - A GIFT OF LIFE

(O.R.B.O., AIIMS, 26588360, 26593444 www.orbo.org Helpline - 1060 (24 hrs service)



डा. बी. आर. अम्बेडकर संस्थान रोटरी कैंसर अस्पताल
The Rotary Cancer Hospital
/A.I.I.M.S. HOSPITAL
Patient Department
NG PROHIBITED IN HOSPITAL PREMISES

DR. B.R.A. IRCH/ AIIMS, NEW DELHI

IRCH No. 264229

Clinic Paed Surgery Clinic

Deptt. PAEDIATRIC SURGERY-IRCH

General

नाम आरोहि राठोर

Name AROHI RATHOR

D/O- RAMU RATHOR

Phone No. 8882358553

Address VILL. AND PO SAHADI PUR DS JALON, UTTAR PRADESH.

Reg. Date-07/10/2021

Clinic No. 2021/4056



UHID-105487764

Sex/Age F/2Y

Room 6 (Shift: Afternoon)

बॉरोविं पंजीकृत सं/O.P.D. Regn. No.

जन्म तिथि/Date of B

लिंग
Sex

आयु
Age

निदान/Diagnosis

FUC Pre Sacral MS (OMAS)

उपचार/Treatment

दिनांक/Date

6/4/23

02 MAY 2023

6 Rem on 5-10-23

5/10/23

Aug 18

wt - 7.5kg

ht - 90cm

Excision on 13/12/21 (S.O).

On Aug ACTH : 3/8/21 → currently on 0

Has behavioural issues.

No other complaints

O/E - L.S. dist

P/A - Skin well-healed

NO mass palpable.

Advice

PIU on 11/11/24 at 2PM to USHWA

lye

अंगदान-जीवन का बहुमूल्य उपहार/ORGAN DONATION - A GIFT OF LIFE

O.R.B.O., AIIMS, 26588360, 26593444, www.orbo.org Helpline - 1060 (24 hr)

बाहर से आने वाले रोगियों के लिए धर्मशाला की सुविधा उपलब्ध है/Dharamshala facility is available for

भारत सरकार

Government of India



रामू राठीर

Ramu Rathaur

जन्म तिथि / DOB : 20/10/1995

पुरुष / Male



2455 8565 9350

मेरा आधार, मेरी पहचान



भारतीय विशिष्ट पहचान प्राधिकरण

Unique Identification Authority of India



पता: S/O लल्ला सिंह राठौर, 30, शहजादेपुर,
जालौन, शहजादेपुर, जालौन, उत्तर प्रदेश,
285130

Address: S/O Lalla Singh Rathaur, 30,
shahjadepur, jalaun, Shahjadepur, Jalaun,
Uttar Pradesh, 285130



2455 8565 9350



1947



help@uidai.gov.in



www.uidai.gov.in



भारत सरकार
Government of India



बाल आधार

Issue Date : 21/09/2021



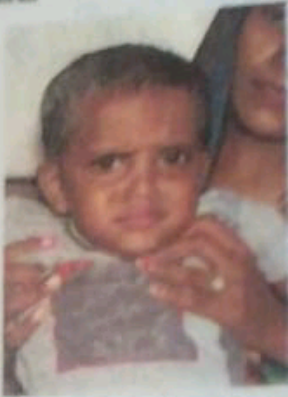

आरोही

Arohi

जन्म तिथि / DOB : 07/10/2019

महिला / Female

यह आधार 5 वर्ष की उम्र तक ही वैध है

7006 0930 3761

मेरा आधार, मेरी पहचान